









# What is the best diagnosis?

- A. Liposarcoma
- B. Lipoblastoma
- C. Encapsulated Fat Necrosis
- D. Erythema nodosum
- E. Spindle cell lipoma

# Encapsulated Fat Necrosis

Circumscribed nodule of fat with connective tissue membrane



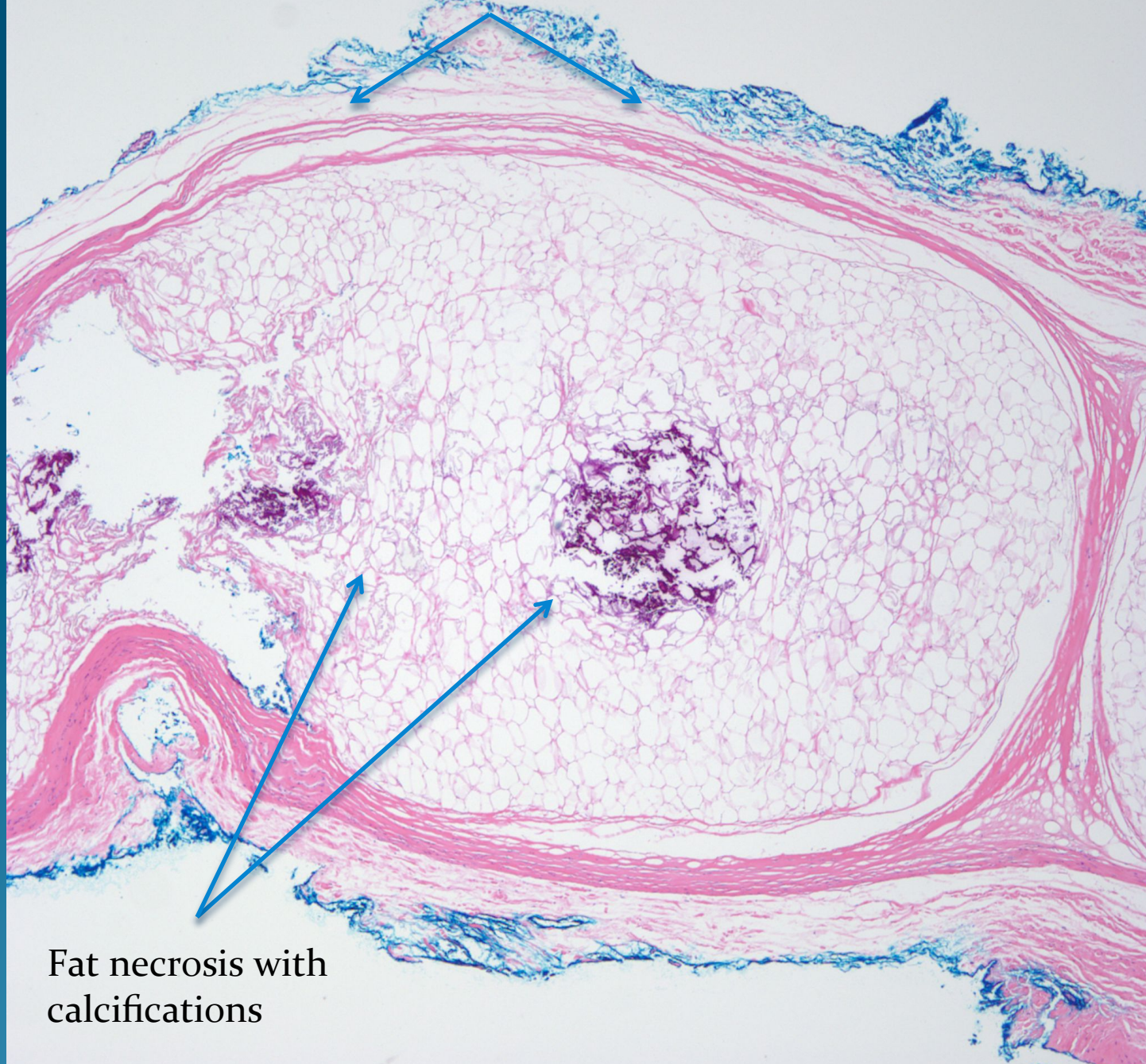

Fat necrosis with  
calcifications